# RENAL PATHOLOGY IN SYSTEMIC LUPUS ERYTHEMATOSUS: A CLINICO - PATHOLOGICAL STUDY

## P. Angunawela 1 and S. Amarasekera 2

Summary: Of 500 renal biopsies performed between January 1990 to December 1990, 32 biopsies were from patients having systemic Lupus Erythematosus (SLE). The male to femelo ratio of SLE patients was 1:7. The mean age of the males was 34 years, and of the famales 27 years. The histological pattern varied between normal glomeruli to extensive glomerulosclerosis. Each type of glomerulonephritis was classified according to the modified World Health Organization (WHO) Classification.

14% of the patients had histologically normal glomeruli (WHO Class I), 19% had mesangial nephropathy (WHO Class II), 18% had focal segmental tyge of glomerulonephritis (WHO Class III), 41% had diffuse proliferative glomerulonephritis (WHO Class IV), 4% had membranous nephropathy (WHO Class V), and 4% had extensive glomerulosclerosis (WHO Class VI).

Although the value of renal biopsy has been questioned we, conclude that it is a most importan investigation in the management of lupus nephritis.

Key words: Systemic Lupus Erythematosus, incidence, classification.

### INTRODUCTION

Lupus erythematosus is a systemic autoimmune disease that affects both adults and children, and has a wide variety of clinical manifestations. Based on clinical signs of renal disease the incidence of renal involvement in adult patients ranges from 50% to 80% (1). Clinicopathological correlations have demonstrated a significant relationship between the underlying histopathology of renal disease and the subsequent clinical course (2,6). Because of the broad spectrum of lesions that have been seen in patients with lupus erythematosus. the World Health Organization (WHO) proposed a classification of lupus nephritis that included all morphological patterns (1). The modified WHO classification as quoted by Gladman (2) comprises 6 main classes (Table 1). The importance of this classification is that, based on it, a renal biopsy can be used to determine the probable prognosis of an individual in terms of survival and renal function. It also enables the clinician to select the appropriate medication for each case. This is a report of a study of 32 patients clinically confirmed as systemic lupus erythematosus, to ascertain the relationship clinical renal manifestations and the histological and findings. between the immunological findings.

<sup>1.</sup> Head, Department of Pathology Jon Staw Zalburg Digoscorping Bondool 2 - 2015-016

<sup>2,</sup> Final Year Medical Student, Faculty of Medicine, Colombo 8.

## Table 1. WHO morphological classification of lupus nephrttis (modified)

#### i. NORMAL GLOMERULI

- (a) Nil by all techniques
- (b) Normal by light, but deposits on electron microscopy or immunofluorescence.

#### PURE MESANGIAL ALERATIONS (mesangiopathy) ii.

- (a) Mesangial widening and/or mild hypercellularity (+)
- (b) Moderate hypercellularity (++) a second selected to the samuel

#### A FOCAL SEGMENTAL GLOMERULONEPHRITIS

- .dea (a) Active necrotizing lesions small asset here designificant asset
- (b) Active and sclerosing lesions
  - (c) Sclerosing lesions

### iv. DIFFUSE GLOMERULONEPHRITIS

- (a) Without segmental lesions
  - (b) With active necrotizing lesions
- (c) With active and sclerosing lesions
  - (d) With sclerosing lesions and design and the management of notice treatment

# DIFFUSE MEMBRANOUS GLOMERULONEPHRITIS

- (a) Pure membranous glomerulonephritis
- (b) Associated with lesions of category II
- (c) Associated with lesions of category III
- (d) Associated with lesions of category V

# vi. ADVANCED SCLEROSING GLOMERULONEPHRITIS on clinical signs of renal disease the incidence of renal involvement in adult

# vgolodisquied gaiving MATERIALS AND METHODS

The study was conducted on patients having systemic lupus crythematosus uudergoing renal biopsy in the Professorial Unit of Medicine, General Hospital. Colombo from January 1990 to December 1990. All the patients were hospitalized and evaluated clinically by the physicians in the nephrology team. Laboratory investigations for renal disease, including urine culture, routine blood count, ESR, blood for LE cells, antinuclear factor and double stranded DNA antihodies were done. To yours no more a selection was not notice been

Two cores of renal biopsies were obtained from all patients. One core of tissue was fixed in Duboscq Brazil Solution (Modified Boin's Sloution) for light microscopy and the other in 10% formal saline for immunohistochemical studies. Electron microscopic studies were not perfomed as gluteraldehyde fixed renal tissue was not available.

#### LIGHT MICROSCOPY

Paraffin sections were made from tissue fixed in Duboscq Brazil Solution (DBS). Sections were stained with Haematoxylin and Eosin (H & E), Periodic Acid Schiff (PAS) and Silver Methanamine. Depending on the histological features, they were classified according to the modified WHO classification of lupus nephritis (2).

### **IMMUNOHISTOCHEMISTRY**

The biopsies fixed in formal saline were used for immunohistochemical studies. Paraffin sections were made at 2-3 m $\mu$  thick. Immunohistochemical (IHC) staining was performed using the Avidine Biotin Complex (ABC) method (3, 4). All primary antisera were obtained commercially from Hoechst Behring Laboratories. Secondary Antibody and ABC were obtained from Dakopats, Denmark. Trypsin was obtained commercially from Sigma Chemicals. Reagent activity was confirmed with known positive and negative biopsies as controls

All sections were deparaffinised in xylene and brought to alcohol. Endogenous peroxidase activity was inhibited by reacting with hydrogen peroxide and methanol. The sections were then trypsinised for 15 minutes, washed with phosphate buffer and nonspecific proteins were blocked by adding 10% egg white solution, because normal swine serum was not available. The sections were then incubated at room temperature for 30 minutes with primary antisera; IgG, 1/800 dilution, IgA 1/600 dilution, IgM 1/500 dilution, C 3 1/300 dilution and fibrinogen 1/600 dilution, After washing with buffer solution biotinylated second antibody was added. ABC complex was added and after washing with the buffer solution the colour was developed with Diamino Benzidine (DAB). The stained sections were examined under the light microscope to identify the presence of immunocomplexes indicated by a brown stain.

#### RESULTS

Out of 32 patients, 8 presented with Nephritic Syndrome. Another 10 patients presented with mild proteinuria and haematuria. Two of them also had mild oedema. 8 patients had only proteinuria, 4 had nephrotic syndrome, and the other 2 patients presented with rapidly progressive renal failure.

Table 2. Clinical Presentation of WHO Classes

with my mailing				
3	Proteinuria			
and/ol/mild h	Proteinuria/Haematuria			
2	Nephrotic Syndroma			
Am t-3 is one	Proteinuria			
enibivA adi gu	Proteinuria/Haematuria			
and Age we	Nephritic Syndrome			
ma a 2 leag as	Proteinuria/Haematuria			
finised In xy inhibited by re-	Proteinuria/Haematuria with oedema			
then trypsin edifici p <mark>ř</mark> etens	Nephrotic Syndrome			
	Proteinuria Proteinuria			
seek 600 diluti 600s dilution	Proteinuria/Haematuria/ oedema			
	d after washing with the built			
stained Elections	Proteinuria/Hacmaturia			
imi to sonozan Liki li	Rapidly progressive			
5	Nephritic Syndrome			
ne Professioni .to Dalember 1	Nephrotic Syndrome			
nted with 140pi anuria 1 nd had broteinuria.	Rapidly progressive renal failure			
	and the Arbital arbital and the arbital arbita			

Under the light microscope 4 patients (14%) had normal glomeruli (Fig.1). The capillary basement membranes were thin and regular. The tuft cellularity was normal. There was no tubulointerstitial disease. The WHO classification of these patients is shown in Table 2. 7 patients (19%) had pure mesangial alterations (Fig. 2). The PAS positive mesangial matrix was very prominent, but the rest of the glomerular tufts were within normal histological limits. Another 6 patients (18%) had focal segmental glomerulonephritis (Fig. 3). One segment of the glomerular tuft showed proliferation of mesangial cells and endothelial cells with fibrinoid necrosis. Some glomeruli were spared. 13 patients (41%) had diffuse proliferative glomerular nephritis (Fig. 4), In these biopsies all glomeruli were involved and enlarged. The tuft cellularity was increased due to proliferation of mesangial endothelial cells. Fibrinoid material and inflammatory exudate were also seen within the tufts.

One patient (4%) had membranous nephropathy. The capillary basement membranes were uniformly thickened and the silver stain showed basement membrane spikes characteristic of this lesion (Fig. 5). There was no proliferation of the glomerular tuft.

One patient (4%) had end-stage renal disease with extensive glomeru-losclerosis. There was marked tubulointerstitial disease with fibrosis. Blood vessels were markedly thickened,

Out of 32 biopsies stained by the ABC method, 2 were overstained and the results were not recorded. Out of the other 30 remaining biopsies 3 did not contain any immnne complexes, C3 or fibrinogen (Table 3). Histologically these biopsies showed normal glomeruli, Another biopsy which showed. normal glomeruli histologically revealed IgG immunocomplexes

IgG, IgM, and C<sub>3</sub> were seen in patients having histological pattern of focal segmental and diffuse proliferative type of glomerulonephritis.

IgG and C3 was seen in membranous nephropathy. One biopsy which showed glomerulosclerosis had IgG, IgM. IgA immunomplexes and C3.

not performed, they cannot be definitely categorised as Class 1 of Consequent However, out of the four one had IgG immunocomplexes in the mesangium and should therefore be classified either as Class I B or Clas II A.

Diffuse productative giomerationeparties is die patients who are renal lesions in SLE, occuring in 45% or 50% of the patients who are

Table 3: The Results of Immunohistochemical Stains.

No. of	Histological	WHO	Immune Complexes Present				
Biopsies	Diagnosts	Class	IgG	IgM	IgA	C3	Fibr- inogen
13	Diffuse Prolif-	IV	bsworl Fosts	+	lurome nirdii	in and	o Jaquigs Hoo Jailar
sqoid Cs	erative de la	r galure	molg is	Vilenti	dong É	en Niby	bad (\%1)
6	Focal Segmental	III		bovis +	on noi	is tile	il glomer ue ib pr
5	Mesangial Proli-	niniw	moss c	ala, pre	Y +15	427.13	fla <u>m</u> malq
omisend () log 3 on	ferative Minimal	ous (nag and the s le <b>!</b> ion	embrar kéned of thi	nade n ly thic cristle	¢∦4∦, miform ohaπac		One combranes combrado
1	Minimal	1	+	lar_tuf	rjamek	3 <u>- 2</u> 41	oppoint
on pla or	Membranous Glomerulo Scle-	V VI	udut + 11	had marked nothing	(3 <u>°4</u> ) 3 28 W 2 U Do	noing rad I Mata	One Sister Osis.
rstained a	rosis	inc ABC	yd by	STOTE CS SIAI	bropsi	of 32	шO

# Discussion of the second manual allowed more allowed the second second second manual allowed more allowed the second seco

Lupus Nephritis affects both children and adults. In our study there were 2 female children, aged 6 and 10 years, and the others (30) were adults. The commonest clinical symptoms in our study were proteinuria and haematuria, which were seen in 10 patients. Out of these ten patients 40% had Class IV lesions, 30% had Class III lesions, 20% had Class II and 10% had Class I lesions,

Normal glomeruli or Class I lesions are very rare (5), although there were 4 patients in the study (14%). Since electron microscopic studies were not performed, they cannot be definitely categorised as Class I or Class II. However, out of the four one had IgG immunocomplexes in the mesangium and should therefore be classified either as Class I B or Clas II A.

Diffuse proliferative glomerulonephritits is the most serious of the renal lesions in SLE, occuring in 45% or 50% of the patients who are

biopsied (5). In the study 41% of patients showed this type of glomerulonephritis or Class IV lesions. The prognosis in this category of lesion is bad (6, 7). One patient presented with a rapidly progressive type of renal failure.

In patients with normal glomeruli (WHO Class I), mild mesangial hypercellularity (WHO Class II) and with membranous nephropathy (WHO Class V), renal function is preserved for long periods, although patients with the membranous lesion commonly exhibit heavy proteinuria and the nephrotic syndrome.

In our study 12 of the 32 patients (35%) belonged to this category of non-proliferative lesions. The other 65% had proliferative lesions like focal, segmental or diffuse proliferative and end stage renal disease.

Active or proliferative and chronic lesions on biopsy have been shown to be an indicator for poor renal outcome (6).

Immunocomplexes are present in large amounts in proliferative lesions. However in this study all 5 patients with mesangial nephropathy contained IgM, IgA and C<sub>3</sub>. Another striking feature was that, in Class VI lesions, IgG, IgM, IgA immunocomplexes were present along with C<sub>3</sub>. Immunocomplexes which are deposited in the glomerular tufts are either dissolved or absorbed with time. Therefore the patient who had extensive glomerulosclerosis may not be in a very late stage of the lesion, but probably had extensive proliferative lesions which caused sclerosis of the glomeruli.

All 32 patients in the study had clinical signs of renal involvement and it is necessary to evaluate renal morphology in these patients in order to decide on the form of treatment, and to predict the long term prognosis.

#### **ACKNOWLEDGEMENTS**

We wish to thank Professor Rezvi Sheriff for giving permission to study these patients and for providing renal biopsies, Miss J. L. Padmani for her technical assistance and Miss Sandya Nanayakkara for secretarial assistance.

#### ground to some side bound REFERENCES is about all (C. hairmaid

- Juan Rosai. Ackerman's Surgical Pathology
   7th Edition, Vol. 1
   Washington D. C. V. Mosby Company, 1989; p. 841
- 2. Gladman D D, Murray B, Cole E, Ritchie S, Chang C, Churg
  J. Kidney biopsy in systemic Lupus Erythematosus. A
  Clinical Morphological Evaluation.
  Quarterly Journal of Medicina 1989 New series; 73(272): 1125 1133
- 3. Angunawala P. Immunohistochemistry in Renal Pathology. Ceylon Medical Journal 1991; 36(3): 92 – 94
- 4. Hsu S M, Raine L. Protein A, avidin and biotin immunohistochemistry.

  Journal of Histochemistry and Cytochemistry 1981; 29: 1349 53
  - Cotran R S, Kumar V, Robbins S. Robbin's Pathology Basis
     of Disease 4th Edition
     London: W. B., Saunders 1989; p. 198
- 6, Baldwin D S, Gluck M C, Lowenstien J, Gallo G R.
  Lupus Nephritis, Clinical course as related to
  morphologic forms and their transitions.
  American Journal of Medicine 1977; 2: 12 30
- 7. Appel G B, Silva F G, Pirani C L, Meltzer J L, Estes D.
  Renal Involvement in Systemic Lupus Exythematosus.
  A study of 56 patients emphasizing histologic Classification.
  Medicine 1978; 57: 371 410

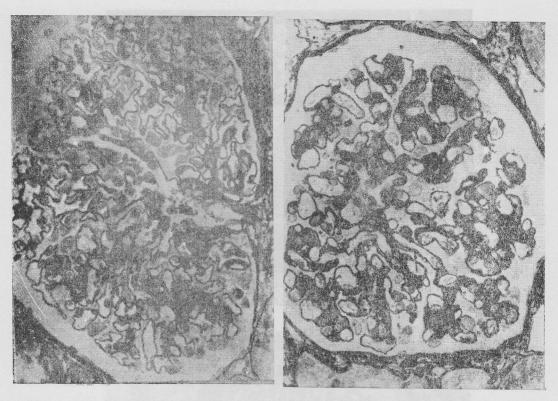

Fig. 1. Section of glomerulus stained Fig. 2. Sections of glomerulus stained with silver methanamine, showing normal capillary loops and basement membranes (X 400).

with PAS / Silvermenthanamine showing prominent mesangial matrix (X 400).

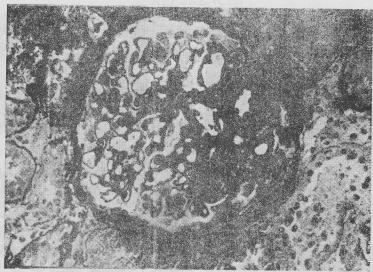

Fig. 3. Section of glomerulus stained with PAS/Silvermethanamine showing focal segmental glomerulo nephritis (X 400).

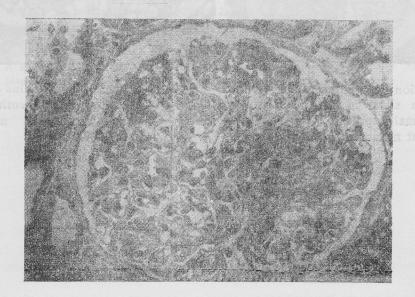

Fig. 4. Section of glomerulus stained with haematoxylin and eosin showing increased tuft cellularity and infiltration by polymorphs (X 400).

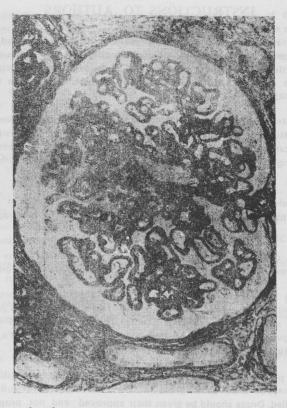

Fig. 5. Section of glomerulus stained with silvermethanamine showing thickened capillary basement membranes with "spikes" (X 400).

Research papers. reviews and short communications may be submitted for editorial consideration. Research papers should describe original investigations or technological achievements. Reviews should be critical evaluations of existing knowledge in a specialised field. Short communications may be submitted if the results are of sufficient importance to merit publication in advance of a full paper.

Papers are accepted for consideration with the understanding that they have not been submitted or accepted for publication or published elsewhere. Each paper is examined by two or more referees prior to publication. Papers are edited to increase clarity and ease of communication. The editors retain the right to shorten the atticle and make changes to conform to the conventions of the Journal.

Manuscripts should be submitted in triplicate, typed throughout in double spacing on one side only with a margin 4 cm wide, on the left hand side of the page. The pages mus be numbered.

Page one should contain the full title of the paper, fhe family name (s) and initials of the author (s) and name and address of the establishment where the work was carried out.

The second page should contain an abstract which should be a summary of the entire paper and intelligible without reference to the paper. The text should begin on page three. References and acknowledgements should be on separate sheets. The last page should indicate the number of manuscript pages, figures and tables submitted, the proposed running title, key words and the name and address of the person to whom the proofs should be sent.

Only recognised physical and chemicl abbreviations should be used. Abbreviations such as MCHC and MCV may be used as long as, in the first usage, the full term is stated and the abbreviation identified. Drugs should be given their approved and not proprietary names. Only S1 units may be used. Sclentific names of plants and microorganisms will be printed in italics and should be underlined in the manuscript. In the first citation, genus, species and authorty mus be given:

e. g. Vigna radiata (L) Wilczek.

In later citatious the generic name may be abbreviated to its initial letter e.g. V. radiata

Tables. Each table should be typed on a separate sheet. They should be numbered consecutively in Arabic numerals, The legend of each table should be such that the general meaning of the table is clear without reference to the text. The preferred position of each table should be indicated in the manuscript.

Figures. Each figure (graph, drawing, photograph) should be numbered in sequence with Arabic numerals. The amount of lettering on a drawing should be reduced as far as possible. Illustrations should be in line drawings in Indian ink on plain white paper. Legends to figures should be typed on a separate sheet. Each figure should be identified on the reverse with the running title of the paper and figure number.

References. Refrences to other work in the body of the script should be indicated by a number in parenthesis, the references being numbered in the order in which they appear in the text, The list of references should be on a separate sheet of paper at the end of the article

and should include: the authors' names followed by initials, title of the article, title of journal (in full), year of publication, volume number in Arabic numerals and the number of the first and last pages in Arabic numerals. When the reference is to e book, the author's name and initial should be followed by the title, editor's name and volume number of edition, page (p. or pp.), town of origin, name of publisher and year of publication.

- Wilson W. E. Observations relating to the innervation of sweat glands in the face.Clinical Science 1936; 2; 273 286.
- Dews P. B. In; Pharmacology in Medicine, ed. Drill VA, 2nd Edition. New York: McGraw - Hill 1958; p. 309
- Zitnack A. In; Chronic cassava toxicity: proceedings of an inter disciplinary workshop, London, England. 29 30 January 1973.

Ottawa: International Development Research Centre (IDRC - 00e) 1973; pp. 89 - 95.

**Proofs.** Corrected proofs must be returned to the Editors without delay. Responsibility for correcting proofs rests on the authors.

Reprints. Ten reprinfs will be supplied free of charge for each article. Additional copies may obtained according to the rates which will be sent on application when the proofs are returned to the Editors.

Manuscripts to be published should be sent to the Editars, C/o Faculty of Medicine, Kynsey Road. Colombo 8. Sri Lanka.